

Name: **STANLEY GENTOO**ID: **G1 LEFT EYE**DOB: **16/06/1995**Age: **26**

Exam date: 16/06/2021

Gender: Male

Eye: **Left**

Comments: Left eye only

**L**16/06/2021 18:04:17 TQF: **OK**

ANTERIOR | SINGLE | TOPO

Topography 8x8 mm

Eye preview



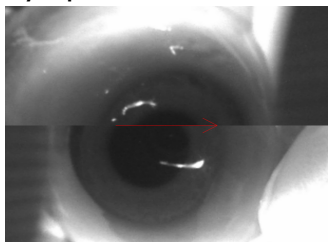

Axial [Anterior]



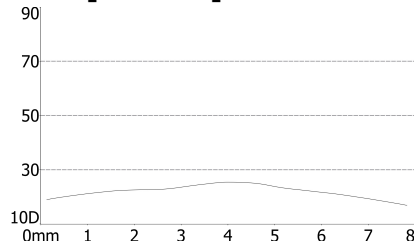

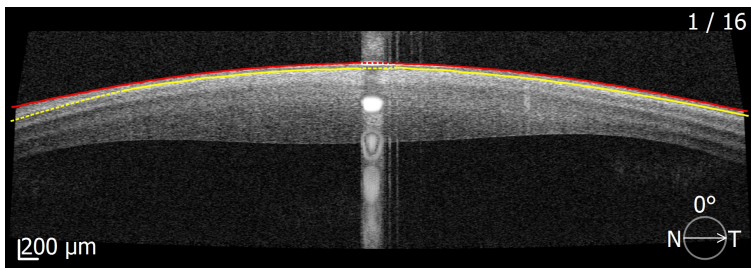

Central keratometry (SimK)

Anterior			
Kf	22.9D @ 31°	min K	23.6D @ 121°
Ks	23.6D @ 121°	avg K	23.2D
Cyl	0.7D ax 31°	Ecc	1.00
Posterior			
Kf	-	min K	-
Ks	-	avg K	-
Cyl	-	Ecc	-
Real			
Kf	-	min K	-
Ks	-	avg K	-
Cyl	-	Ecc	-
Central Power			
Ant	24.1D	Post	-
Real	-	CCT	819µm

